

# Recurrent Breast Abscesses due to Corynebacterium kroppenstedtii , a Human Pathogen Uncommon in Caucasian Women

Anne Le Fleche-Mateos, Nicolas Berthet, Fabienne Lomprez, Yolande Arnoux, Anne-Sophie Le Guern, India Leclercq, Ana Maria Burguière, Jean-Claude Manuguerra

# ▶ To cite this version:

Anne Le Fleche-Mateos, Nicolas Berthet, Fabienne Lomprez, Yolande Arnoux, Anne-Sophie Le Guern, et al.. Recurrent Breast Abscesses due to Corynebacterium kroppenstedtii , a Human Pathogen Uncommon in Caucasian Women. Case Reports in Infectious Diseases, 2012, 2012, pp.120968. 10.1155/2012/120968 . pasteur-02572633

# HAL Id: pasteur-02572633 https://pasteur.hal.science/pasteur-02572633

Submitted on 13 May 2020

HAL is a multi-disciplinary open access archive for the deposit and dissemination of scientific research documents, whether they are published or not. The documents may come from teaching and research institutions in France or abroad, or from public or private research centers. L'archive ouverte pluridisciplinaire **HAL**, est destinée au dépôt et à la diffusion de documents scientifiques de niveau recherche, publiés ou non, émanant des établissements d'enseignement et de recherche français ou étrangers, des laboratoires publics ou privés.



Hindawi Publishing Corporation Case Reports in Infectious Diseases Volume 2012, Article ID 120968, 5 pages doi:10.1155/2012/120968

# Case Report

# Recurrent Breast Abscesses due to Corynebacterium kroppenstedtii, a Human Pathogen Uncommon in Caucasian Women

Anne Le Flèche-Matéos,¹ Nicolas Berthet,²,³ Fabienne Lomprez,¹ Yolande Arnoux,¹ Anne-Sophie Le Guern,⁴ India Leclercq,¹ Ana Maria Burguière,¹ and Jean-Claude Manuguerra¹

Correspondence should be addressed to Anne Le Flèche-Matéos, anne.le-fleche@pasteur.fr

Received 6 March 2012; Accepted 8 July 2012

Academic Editors: R. Colodner and A. C. Sena

Copyright © 2012 Anne Le Flèche-Matéos et al. This is an open access article distributed under the Creative Commons Attribution License, which permits unrestricted use, distribution, and reproduction in any medium, provided the original work is properly cited.

Background. Corynebacterium kroppenstedtii (Ck) was first described in 1998 from human sputum. Contrary to what is observed in ethnic groups such as Maori, Ck is rarely isolated from breast abscesses and granulomatous mastitis in Caucasian women. Case Presentation. We herein report a case of recurrent breast abscesses in a 46-year-old Caucasian woman. Conclusion. In the case of recurrent breast abscesses, even in Caucasian women, the possible involvement of Ck should be investigated. The current lack of such investigations, probably due to the difficulty to detect Ck, may cause the underestimation of such an aetiology.

## 1. Background

The majority of corynebacteria are normal skin flora. It usually is difficult to distinguish between infection, colonization, and contamination by isolated bacteria. By contrast, our Corynebacterium kroppenstedtii (Ck) strain was isolated as monomicrobial culture. Ck is a lipophilic Corynebacterium. Its first isolation was described in 1998 from human sputum [1]. It has also been found in association with inflammatory breast diseases [2]. In 2003, Taylor et al. observed that the incidence of corynebacteria-associated inflammatory breast diseases was much higher in Maori women than women of European descent in whom this type of infection is rare [2]. This species of Corynebacterium does not contain mycolic acids and needs lipids for its growth. This is why, the mammary areas, rich in lipids, are favourable to its development and its proliferation. This physiological feature explains the uncommon tissue tropism of this rare bacterium and its ability to efficiently grow in breasts.

#### 2. Case Presentation

A 46-year-old Caucasian woman presented recurrent breast abscesses. The patient's medical history revealed that she was a nonsmoker and did not take any kind of medication and she did not have a recent history of breast-feeding. Before symptoms began, there was no sign of breast lesion. Seven months earlier, the first symptom (Month 0 = M0) was a brutal onset of pain in the left breast, with no fever and no other symptom. One month later (M1), the first echography and mammography showed a left external para-areolar mass measuring  $24 \text{ mm} \times 16 \text{ mm}$ . This hyperechoic mass was surrounded with an hypoechoic and hypervascular halo. At that time, the patient was treated with oral amoxicillin-clavulanic acid 3 g-0.375 g three times a day for 8 days. The patient showed neither clinical nor radiological improvement. After the first course of treatment, the patient was sampled. Cytological and histological analyses of the fine needle aspiration and the biopsy, respectively, did not reveal any sign of

<sup>&</sup>lt;sup>1</sup> Institut Pasteur, Cellule d'Intervention Biologique d'Urgence (CIBU), 75724 Paris, France

<sup>&</sup>lt;sup>2</sup> Institut Pasteur, Epidémiologie et Physiopathologie des Virus Oncogènes, 75724 Paris, France

<sup>&</sup>lt;sup>3</sup> Centre National de Recherche Scientifique, URA 3015, 75724 Paris, France

<sup>&</sup>lt;sup>4</sup> Institut Pasteur, Laboratoire du Centre Médical, 75724 Paris, France

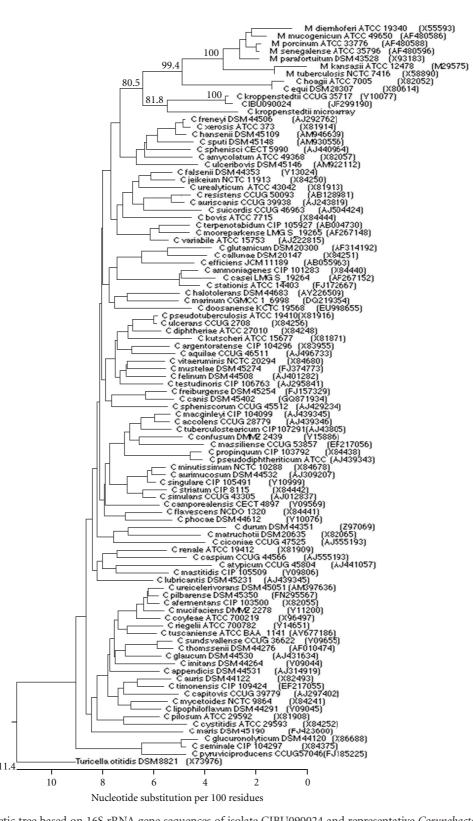

FIGURE 1: Phylogenetic tree based on 16S rRNA gene sequences of isolate CIBU090024 and representative *Corynebacterium* and *Mycobacterium* species, constructed using the neighbour-joining method. Bootstrap values >50% (based on 1000 replicates) are given at branching points. GenBank accession numbers are given in parentheses. All sequences come from type strains. *Turicella otitidis* DSM 8821<sup>T</sup> was used as an outgroup.



FIGURE 2: (a) Corynebacterium kroppenstedtii (Ck) isolation subculture on horse blood agar after 48 h of incubation in aerobic conditions (original magnification, ×25). The first isolation was obtained after 4 days (not shown). (b) Ck isolation subculture on horse blood agar supplemented with 1% Tween 80 after 48 h of incubation in aerobic conditions (original magnification, ×25). The colonies were nonpigmented, small (diameter less then 1 mm), smooth, round, matt, and nonhaemolytic.

malignancy. Three months later (M4), the first surgery allowed to examine the lesion. The patient then received a second course of treatment with amoxicillin-clavulanic acid 3 g-0.375 g three times a day for 10 days. The sampled purulent liquid was sent to a hospital bacterial laboratory for routine and basic analysis, which showed negative results. Six months later (M6), the pain reappeared and the clinical examination revealed para-areolar swelling. A second echography was performed and showed two masses of 30 and 35 mm in the areolar region of the left breast. These masses were hypoechoic and heterogeneous. The lesion was delimited by a thick membrane containing thick pus. Determining the concentration of the C-reactive protein and the blood cell count revealed normal values. One month after (M7) and just before a second surgery, a needle biopsy was performed on one abscess and sent to our laboratory. We isolated and identified, by 16S rRNA gene sequencing as described below, a Corynebacterium kroppenstedtii from the clinical sample, which was monomicrobial. The second surgery removed both abscesses, which were sent to a pathology laboratory to search for bacteria including acid-fast bacilli and parasites: none of them were detected. A drain was put in place and left for 10 days. The patient was treated with oral pristinamycin (500 mg three times a day for 15 days) because of its good tissular availability. At M28, the patient has not had any relapse. Therefore, the pristinamycin treatment was efficient to clear the infection, contrary to both treatments by amoxicillin-clavulanic acid despite the strain being sensitive to amoxicillin in vitro.

A Gram stain of the pus showed numerous polymorphonuclear leukocytes, but no bacteria by light microscopy. The pus was inoculated onto trypticase soy agar plates containing 5% horse blood and chocolate agar plates

(BioMérieux, Marcy l'Etoile, France) and incubated at 37°C in air supplemented with 5% CO2. The first isolate was observed after 4 days of incubation. Exactly ten colonies were isolated. The colonies on blood agar were nonpigmented, small, with a diameter of less than 1 mm, smooth, round, matt, and nonhaemolytic. Cells were Gram-positive, nonmotile, non-spore-forming, and club-shaped and arranged in palisades. The results obtained using the API Coryne system identification strip (bioMérieux, Marcy-l'Etoile, France) did not match with any record in the database of the current version (V3.0) for both our isolate and the type strain of C. kroppenstedtii (CIP 105744<sup>T</sup>). Antibiotic susceptibility was determined by the disk diffusion method and E-test (bio-Mérieux, Marcy-l'Etoile, France) on Mueller-Hinton agar supplemented with 5% horse blood. The results are shown in Table 1. At present, there are few recommendations about the Corynebacterium genus but none about this specific species C. kroppenstedtii. With the Clinical and Laboratory Standards Institute (CLSI) guidelines [3], the antimicrobial susceptibility pattern showed our isolate was susceptible to penicillin G, amoxicillin, cefotaxim, minocycline, kanamycin, gentamicin, erythromycin, pristinamycin, clindamycin, vancomycin, rifampicin, linezolid, moxifloxacin, and resistant to trimethoprim-sulfamethoxazole and fosfomycin.

The complete sequence of the 16S rRNA gene from isolate CIBU090024 was carried out by classical Sanger method as described previously [4]. A total of 1,460 continuous nucleotides were determined. This sequence (GenBank accession number JF299190) was compared to all bacterial sequences available in the GenBank database by using the BLASTN program (http://www.ncbi.nlm.nih.gov/blast/Blast.cgi) and the MegAlign module of the Lasergene software (DNASTAR, Madison, WI, USA). A phylogenetic tree was

Table 1: Disk diffusion method compared with E-test MICs for type strain of C. kroppenstedtii CIP 105744<sup>T</sup> and our isolate CIBU090024.

Antibiotic	Disk diffusion (mm)		E-test MICs (mg/L)	
	C. kroppenstedtii CIP $105744^{T}$	CIBU090024	C. kroppenstedtii CIP $105744^{T}$	CIBU090024
Penicillin G	38	35	0.19	0.47
Amoxicillin	35	45	< 0.016	0.094
Cefotaxime	31	40	0.012	0.023
Minocycline	25	33	0.19	0.047
Kanamycin	11	35	3	0.016
Gentamicin	23	40	0.125	0.125
Erythromycin	40	39	0.016	0.25
Pristinamycin	45	40	NA	NA
Clindamycin	26	26	0.094	0.094
Vancomycin	30	32	0.19	0.50
Trimethoprim-sulfamethoxazole	≤6	≤6	0.047	0.064
Fosfomycin	≤6	≤6	1024	>1024
Rifampicin	45	45	0.004	0.002
Linezolid	25	32	< 0.016	0.094
Moxifloxacin	25	36	0.032	0.047

NA: nonavailable.

generated by using the neighbour-joining algorithm [5] (Figure 1). Our isolate was found to have 0.4% divergence with the type strain of *C. kroppenstedtii*. Isolate CIBU090024 thus belongs to the species *Corynebacterium kroppenstedtii*. A resequencing microarray was used in parallel to the bacteriological methods. This molecular tool was developed for the detection of a massive panel of viral and bacterial agents as well as more than 600 genes involved in pathogenicity or antibiotic resistance [6–9]. Bacterial signatures obtained from the isolate confirmed the bacterial identification. No supplementary data was obtained by this way (Data not shown).

#### 3. Conclusion

As a complement to the classical medical bacteriology methods, the contribution of the sequencing of the gene encoding 16S rRNA remains a major tool in the identification of the aetiology of such diseases. Corynebacterium kroppenstedtii is a species very difficult to isolate and to identify in the standard conditions of pathology laboratories. The shortest possible lag time between sampling and bacterial culture, the longest possible incubation period necessary before the appearance of the first colonies, and the use of a lipid complement are essential factors for bacterial growth and isolation. This is why 1% Tween 80 was added to horse blood agar (Figure 2) [10]. Isolation is necessary for the successful detection, accurate identification, and antibiotic susceptibility testing of this pathogen. Because it is difficult to isolate and identify, this Corynebacterium might be underestimated as the cause of breast abscesses.

## Consent

Informed consent was obtained from the patient for publication of this paper.

#### **Conflict of Interests**

None of the authors declares any conflict of interests.

### **Authors' Contribution**

A. Le Flèche-Matéos, F. Lomprez, Y. Arnoux and A. Sophie Le Guern carried out bacterial cultures and antibiograms. N. Berthet carried out molecular study including hybridization on resequencing microarray. A. Le Flèche-Matéos, A. Maria Burguière and J.-C. Manuguerra participated in experimental design of the study. A. Le Flèche-Matéos, N. Berthet, I. Leclercq, A. Maria Burguière and J.-C. Manuguerra participated in data analysis. A. Le Flèche-Matéos, N. Berthet, A. Maria Burguière and J.-C. Manuguerra participated in the writing of the manuscript. All authors added corrections and suggestions to the paper. J.-C. Manuguerra conceived and coordinated the study. All authors read and approved the final paper.

# Acknowledgments

The authors thank the Institut de Veille Sanitaire (InVS, Saint Maurice, France) for their financial support. This programme was supported by the Programme Transversal de Recherche (PTR DEVA n° 246) financed by Institut Pasteur (Paris, France) and from the sponsorship of Fondation Total-Institut Pasteur. They thank Grégory Jouvion (Unité d'Histophathologie humaine et modèles animaux, Institut Pasteur) for some translation concerning histology and Philippe Riegel (Université Louis Pasteur, Hôpitaux Universitaires de Strasbourg) for his clinical experience. They also thank the Platform of Genotyping of Pathogens and Public Health (PF8) at Institut Pasteur for using the Affymetrix station and Meriadeg Le Gouil for his photography assistance.

## References

- [1] M. D. Collins, E. Falsen, E. Åkervall, B. Sjöden, and A. Alvarez, "Corynebacterium kroppenstedtii sp. nov., a novel corynebacterium that does not contain mycolic acids," International Journal of Systematic Bacteriology, vol. 48, no. 4, pp. 1449–1454, 1998.
- [2] G. B. Taylor, S. D. Paviour, S. Musaad, W. O. Jones, and D. J. Holland, "A clinicopathological review of 34 cases of inflammatory breast disease showing an association between corynebacteria infection and granulomatous mastitis," *Pathology*, vol. 35, no. 2, pp. 109–119, 2003.
- [3] CLSI, Methods for Antimicrobial Dilution and Disk Susceptibility Testing of Infrequently Isolated or Fastidious Bacteria, Approved Guideline. M45-A, Clinical and Laboratory Standards Institute, Wayne, Pa, USA, 2006.
- [4] C. Harf-Monteil, A. Le Flèche, P. Riegel et al., "Aeromonas simiae sp. nov., isolated from monkey faeces," *International Journal of Systematic and Evolutionary Microbiology*, vol. 54, no. 2, pp. 481–485, 2004.
- [5] N. Saitou and M. Nei, "The neighbor-joining method: a new method for reconstructing phylogenetic trees," *Molecular Biology and Evolution*, vol. 4, no. 4, pp. 406–425, 1987.
- [6] N. Berthet, P. Dickinson, I. Filliol et al., "Massively parallel pathogen identification using high-density microarrays," *Microbial Biotechnology*, vol. 1, no. 1, pp. 79–86, 2008.
- [7] N. Berthet, I. Leclercq, A. Dublineau et al., "High-density resequencing DNA microarrays in public health emergencies," *Nature Biotechnology*, vol. 28, no. 1, pp. 25–27, 2010.
- [8] L. Dacheux, N. Berthet, G. Dissard et al., "Application of broad-spectrum resequencing microarray for genotyping rhabdoviruses," *Journal of Virology*, vol. 84, no. 18, pp. 9557– 9574, 2010.
- [9] I. Leclercq, N. Berthet, C. Batéjat et al., "Use of consensus sequences for the design of high density resequencing microarrays: the influenza virus paradigm," *BMC Genomics*, vol. 11, no. 1, article 586, 2010.
- [10] P. Riegel, P. Liégeois, M. P. Chenard, C. Mathelin, and H. Monteil, "Isolations of Corynebacterium kroppenstedtii from a breast abscess," *International Journal of Medical Microbiology*, vol. 294, no. 6, pp. 413–416, 2004.

















Submit your manuscripts at http://www.hindawi.com























